MD RAJAMMED

22/09/2020 16:20:53

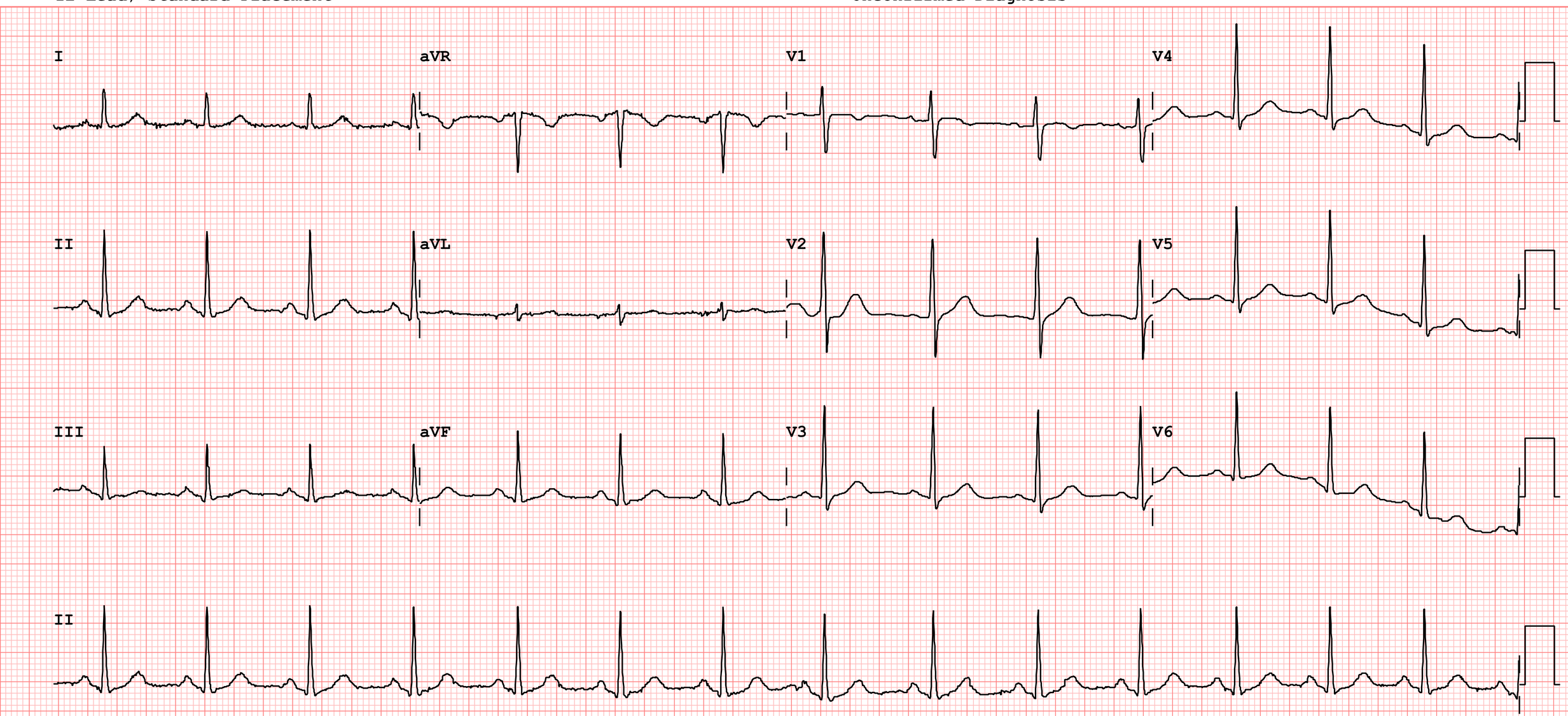
60 Years Male

SRINIVASA HEART CENTRE,HNK,WGL.

Rate	87	. SINUS RHYTHM.....normal P axis, V-rate 50- 99	
RR	690	. ABNORMAL R-WAVE PROGRESSION, EARLY TRANSITION.....QRS area>0 in V2	
PR	156		
QRSD	80		
QT	362		
QTcB	436		
QTcF	410		
--AXIS--			
P	69		
QRS	59	- OTHERWISE NORMAL ECG -	
T	46		

12 Lead; Standard Placement

Unconfirmed Diagnosis



Device: Speed: 25 mm/sec Limb: 10 mm/mV Chest: 10.0 mm/mV F 60~ 0.15-150 Hz 100B CL P?